

Citation: Haga F, Maruko R, Sato C, Kataoka K, Ito Y, Terasaki H (2017) Long-term prognostic factors of chronic central serous chorioretinopathy after half-dose photodynamic therapy: A 3-year followup study. PLoS ONE 12(7): e0181479. https://doi. org/10.1371/journal.pone.0181479

Editor: Demetrios G. Vavvas, Massachusetts Eye & Ear Infirmary, Harvard Medical School, UNITED STATES

Received: April 17, 2017

Accepted: June 30, 2017

Published: July 24, 2017

Copyright: © 2017 Haga et al. This is an open access article distributed under the terms of the Creative Commons Attribution License, which permits unrestricted use, distribution, and reproduction in any medium, provided the original author and source are credited.

Data Availability Statement: All relevant data are within the paper and its Supporting Information files.

Funding: This study was supported in part by Japan Society for the Promotion of Science (JSPS, Tokyo, Japan) KAKENHI Grant Number (16K11265 (YI) and 15H04994(HT)). There was no additional external funding received for this study. The funder had no role in study design, data collection and RESEARCH ARTICLE

Long-term prognostic factors of chronic central serous chorioretinopathy after halfdose photodynamic therapy: A 3-year followup study

Fuminori Haga, Ruka Maruko, Chiaki Sato, Keiko Kataoka, Yasuki Ito*, Hiroko Terasaki

Department of Ophthalmology, Nagoya University Graduate School of Medicine, 65 Tsuruma-cho, Showa-ku, Nagoya, Japan

* yasu@med.nagoya-u.ac.jp

Abstract

Purpose

To evaluate the long-term efficacy and factors involved in the recurrence and persistence of subretinal fluid (SRF) after half-dose photodynamic therapy (PDT) for chronic central serous chorioretinopathy (CSC).

Methods

In this retrospective observational case series, 79 eyes (73 patients) with chronic CSC were treated with half-dose PDT and followed up for at least 3 years. They were divided into successful (64 eyes) and unsuccessful (15 eyes) groups based on SRF absorption and disease recurrence after one PDT session. Age, best-corrected visual acuity (BCVA), central foveal thickness, neuroretinal thickness, height of SRF, subfoveal choroidal thickness, window defect area detected by fluorescein angiography, and PDT spot area were compared between the groups. Factors associated with PDT success and BCVA at 3 years were investigated.

Results

LogMAR BCVA improved from 0.21±0.24 to 0.08±0.16 (P<0.001) at 3 years after PDT. Compared with the unsuccessful group, the successful group had a significantly younger mean age (50.5±9.7 vs. 56.5±9.1 years, P = 0.032) and better baseline BCVA (0.18±0.23 vs. 0.32±0.25, P = 0.034). Other parameters were not significantly different. Multivariate analyses showed that unsuccessful PDT was significantly associated with lower baseline BCVA (P = 0.026) and older age (P = 0.029) and that BCVA at 3 years after PDT was positively associated with baseline BCVA (P<0.001).

Conclusions

Half-dose PDT has a long-term efficacy in chronic CSC. Relatively early PDT may improve anatomic and functional outcomes of chronic CSC.

analysis, decision to publish, or preparation of the manuscript.

PLOS ONE

Competing interests: The authors have declared that no competing interests exist.

Introduction

Central serous chorioretinopathy (CSC) is characterized by the accumulation of subretinal fluid (SRF) in the macula, and it frequently affects young-to-middle-aged men.[1] The risk factors of CSC include the use of corticosteroid medications,[2, 3] pregnancy,[4] psychological stress,[1, 5] type A personality,[6] smoking,[7] and male gender.[8] Indocyanine green angiography (ICGA) has shown the hyperpermeability of choroidal vessels in eyes with CSC,[9] and optical coherence tomography (OCT) has shown that the choroid is thicker in eyes with CSC than in normal eyes.[10] The exact etiology of CSC is unknown, although disturbances in choroidal circulation are suggested to be related to CSC. CSC is generally recognized as a self-limiting disease with good prognosis, and it usually resolves spontaneously within 3–4 months. However, in the long term, approximately half of the patients experience persistent or recurrent SRF.[11, 12] In these patients, the prognosis can be poor due to complications such as diffuse atrophy of the retinal pigment epithelium (RPE), subretinal fibrosis, and thinning of the outer sensory retina.[13]

Laser photocoagulation (LP) is generally used to treat CSC that does not spontaneously resolve. However, CSC with a subfoveal or parafoveal leakage point is difficult to treat with LP because of the complication of scotoma. Chronic CSC with broad and indistinct leakage cannot be treated with LP because of the indistinct leakage point. In 2003, photodynamic therapy (PDT) with full-dose verteporfin was reported as a new treatment for chronic CSC.[14] The reduction of SRF in CSC after PDT is theorized to be caused by short-term choriocapillary hypoperfusion and long-term choroidal vascular remodeling.[14] PDT can be administered for CSC with a subfoveal or parafoveal leakage point and for chronic CSC with broad and indistinct leakage. It has been shown to be effective in reducing SRF and improving visual acuity in chronic CSC.[15–18] However, complications such as secondary choroidal neovascularization (CNV), pigmentary changes of the RPE, and persistent choroidal ischemia can occur after PDT with full-dose, verteporfin.[14, 16, 19, 20] In recent years, PDT with half-dose, instead of full-dose, verteporfin has been conducted in chronic CSC with similar effects and reduced complications.[21–26]

Although the long-term outcomes of half-dose PDT for chronic CSC have been reported, [24, 25] the long-term prognostic factors are unknown. The purpose of this study was to determine the long-term prognostic factors of chronic CSC after half-dose PDT. We investigated the factors related to the recurrence and persistence of SRF in chronic CSC after half-dose PDT. We also assessed the factors related to the visual acuity of chronic CSC at 3 years after half-dose PDT.

Methods

Study participants

We retrospectively reviewed the medical records of chronic CSC patients who have received half-dose PDT from July 2009 to May 2012 at the Department of Ophthalmology, Nagoya University Graduate School of Medicine. CSC was defined as detachment of the neurosensory retina from the macula caused by idiopathic leakage or diffuse leakage from the RPE. Leakage from RPE was detected by fluorescein angiography (FA) and choroidal vascular hyperpermeability was detected by ICGA. Chronic CSC was diagnosed when symptoms of SRF persisted for more than 3 months. The inclusion and exclusion criteria are listed in Table 1. This study was approved by the Institutional Review Board of Nagoya University Graduate School of Medicine. Written informed consent was obtained from all patients. The procedures of this study followed the tenets of the Declaration of Helsinki.

Table 1. Inclusion and exclusion criteria of the patients recruited in the study.

Inclusion criteria

- Patients whose follow-up period was available for more than three years after half-dose PDT
- Persistence of subfoveal fluid on OCT or other subjective symptoms for three months or more
- Presence on FA of active angiographic leakage secondary to CSC
- Choroidal vascular hyperpermeability and abnormal dilation of choroidal vasculature, consistent with a diagnosis of CSC
- Difficult to treat by LP because of leakage from the subfovea, parafovea, or broad area

Exclusion criteria

- Presence of CNV or other maculopathy
- · Presence of choroidopathy that may affect choroidal thickness
- Other ocular diseases that could affect visual acuity
- · Previous treatment by STTA injections and intravitreal anti VEGF injections
- Previous LP within 3 months before half-dose PDT for CSC
- Previous PDT for CSC
- Optic media opacity that could interfere with adequate acquisition of OCT, FA, and ICGA images
- Absolute contraindication for half-dose PDT or FA
- Myopia(≤6D), hyperopia(>6D) and aphakia

PDT, photodynamic therapy; OCT, optical coherence tomography; CSC, central serous chorioretinopathy; CNV, choroidal neovascularization; LP, laser photocoagulation; STTA, sub-tenon triamcinolone acetonide: VEGF, vascular endothelial growth factor; FA, fluorescein angiography; ICGA, indocyanine green angiography

https://doi.org/10.1371/journal.pone.0181479.t001

Photodynamic therapy

All patients received half of the standard dose of verteporfin (3 mg/m²), which was infused over 10 min, followed by laser treatment 15 min after. The laser was delivered to cover the area of choroidal hyperpermeability that was detected during the middle phase of ICGA. The total light energy was 50 J/cm². After treatment, patients were instructed to avoid sunlight for 5 days.

Baseline and follow-up examination

Patients were assessed at baseline and at 1, 3, 6, 12, 24, and 36 months after PDT. Patients were evaluated based on age, gender, previous or concurrent use of corticosteroids, and history of smoking at initial visit. Measurements of best-corrected visual acuity (BCVA), slit-lamp examination, dilated fundus examination, and OCT were performed at each visit. BCVA was measured based on the Japanese standard decimal visual acuity chart at 5 m and was converted to the logarithm of the minimum angle of resolution (logMAR) scale for analysis. OCT was performed with enhanced depth imaging (EDI-OCT) using spectral-domain OCT (Spectralis HRA+OCT, Heidelberg Engineering, Heidelberg, Germany). During post-PDT visits, the locations assessed at baseline were re-examined using the eye-tracking function of Spectralis OCT. OCT images were used to measure central foveal thickness (CFT), neuroretinal thickness (NRT), height of SRF, and subfoveal choroidal thickness (SCT). They were manually measured beneath the fovea on horizontal and vertical OCT images using the built-in caliper function of the Heidelberg Eye Explore software. The average of the horizontal and vertical scan measurements was used in evaluations.

CFT was defined as the distance between the internal limiting membrane and the outer portion of the RPE. Height of SRF was defined as the distance between the outer surface of the sensory retina and the inner portion of the RPE. NRT was calculated by subtracting SRF height from CFT. SCT was defined as the distance between the outer portion of the RPE and the inner surface of the sclera. Baseline FA and ICGA were performed using Spectralis HRA (Heidelberg Engineering, Heidelberg, Germany) in all patients. Window defect was defined as an area of hyperfluorescence on FA without an increase in size from early to late phase. All areas of the window defect on a 30-degree field of view were measured and summed up using the built-in caliper function of the Heidelberg Eye Explore software. Retreatment was considered if SRF persisted for over 1 year after PDT or if SRF recurred and persisted for 3 months.

Study group characteristics

The eyes were assigned to two study groups based on the presence or absence of SRF following PDT. During the follow-up period after PDT, eyes with complete SRF absorption without recurrence were classified in the successful group, whereas eyes with incomplete SRF absorption or recurrence after complete SRF absorption were classified in the unsuccessful group.

Statistical analysis

Statistical comparisons were made between the successful group and the unsuccessful group using Student's *t*-test for numeric data and Fisher's exact test for non-numeric data. Multiple logistic regression analysis was performed to investigate the factors that were significantly associated with unsuccessful PDT. Age, BCVA before PDT, NRT at baseline, SCT at baseline, PDT spot area, and window defect area were assigned as the independent variables for the analysis. Repeated analysis of variance (ANOVA) and Bonferroni post hoc test were used to compare the clinical data at baseline and at 1,3,6,12,24, and 36 months after PDT. SCT subgroup analysis was conducted between the PDT effective group (eyes with complete resolution of SRF within 12 months after PDT) and the PDT ineffective group (eyes with persistent SRF for 12 months after PDT). The PDT effective group included recurrence cases. Multiple regression analysis was performed to investigate the factors that were significantly associated with BCVA at 3 years after PDT. BCVA at 3 years after PDT was assigned as the dependent variable, whereas age, BCVA before PDT, NRT at baseline, SCT at baseline, PDT spot area, and window defect area were assigned as the independent variables for the analysis. Statistical analyses were performed using SPSS version 22.0 (SPSS Inc., Chicago, Illinois, USA). A *P* value <0.05 was considered statistically significant.

Results

79 eyes of 73 chronic CSC patients were included in this study. Among the patients, 61 (84%) were men and 12 (16%) were women with a mean age of 51.7 ± 9.8 years (range, 33-74 years) at the time of PDT. The overall mean follow-up period was 50.1 ± 10.3 months (range, 36-74 months). There were 11 (14%) eyes with previous or concurrent exposure to corticosteroids, 53 (67%) eyes of patients with a history of smoking, and 4 (5.1%) eyes of patients who received LP before PDT. The mean PDT spot area was 12.4 ± 9.6 mm² (range, 3.0-43.0 mm²).

After initial PDT, absorption of SRF was complete in 74 (94%) and incomplete in 5 (6%); 10 (13%) eyes had SRF recurrence. Therefore, 64 (81%) were assigned to the successful group, and 15 (19%) were assigned to unsuccessful group. Recurrence occurred at an average of 30.6 ± 20.6 months (range, 6–64 months) after initial PDT. The SRF-free survival graph is shown in Fig 1. Of the10 eyes that had SRF recurrence, 8 underwent additional PDT and had complete SRF absorption, 1 had SRF that spontaneously resolved a few months later, and 1 eye was not treated because the patient refused further treatment.

The clinical characteristics of the two groups are summarized in Table 2. No significant differences were found between the two groups in terms of gender, previous or concurrent use of corticosteroids, history of smoking, refractive error, CFT at baseline, NRT at baseline, height of SRF at baseline, SCT at baseline, PDT spot area, and window defect area. However, age (P = 0.032) and BCVA before PDT (P = 0.027) showed statistically significant difference between the two groups.

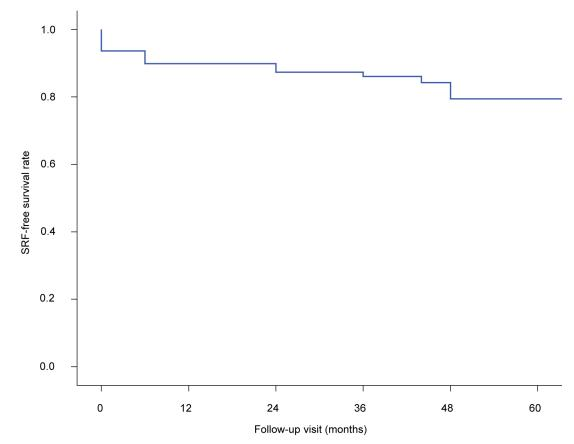

Fig 1. Kaplan–Meier survival plot showing the proportion of eyes without subretinal fluid after initial half-dose photodynamic therapy. Recurrence continued to occur during the 5-year follow-up period.

https://doi.org/10.1371/journal.pone.0181479.g001

Table 2. Comparison of baseline clinical characteristics according to success of half-dose PDT.

	Successful group (n = 64)	Unsuccessful group (n = 15)	<i>P</i> Value
Age (years)	50.5 ± 9.7	56.5 ± 9.1	.032†
Male, n (%)	53 (82.8)	13 (86.7)	>0.999*
Previous or concurrent use of corticosteroid, n (%)	7 (10.9)	4(26.7)	.206*
History of smoking, n (%)	46 (71.9)	7(46.7)	.074*
Refractive error (SE, diopters)	-0.4 ± 1.7	-0.5 ± 2.0	.940†
BCVA (logMAR)	0.18 ± 0.23	0.32 ± 0.25	.034 [†]
Central foveal thickness (µm)	326.6±87.9	298.9 ± 111.6	.302†
Neuroretinal thickness (µm)	179.5 ± 37.5	166.5 ± 22.2	.221†
Subretinal fluid height (µm)	146.3 ± 84.9	128.0 ± 114.6	.486 [†]
Subfoveal choroidal thickness (µm)	431.3 ± 130.7	366.4 ± 100.1	.076†
PDT spot area (mm ²)	12.6±9.9	11.6±8.5	.704†
Window defect area (mm ²)	6.4 ± 8.9	6.3±7.7	.969 [†]

PDT, photodynamic therapy; SE, spherical equivalent; BCVA, best-corrected visual acuity; logMAR, logarithm of the minimal angle of resolution Data are presented as mean ± standard deviation

*Fisher exact test

[†]Student *t*-test

https://doi.org/10.1371/journal.pone.0181479.t002

Best-corrected visual acuities

The mean BCVA at baseline and at 1, 3, 6, 12, 24, and 36 months after PDT was 0.21 ± 0.24 , 0.17 ± 0.22 , 0.12 ± 0.20 , 0.09 ± 0.22 , 0.07 ± 0.21 , 0.07 ± 0.17 , and 0.08 ± 0.16 , respectively. Baseline BCVA significantly improved at 6, 12, 24 and 36 months after PDT (all *P*<0.001). In the successful group, the BCVA at baseline and at 1, 3, 6, 12, 24, and 36 months after PDT was 0.18 ± 0.23 , 0.16 ± 0.21 , 0.09 ± 0.17 , 0.06 ± 0.19 , 0.04 ± 0.18 , 0.05 ± 0.16 , and 0.05 ± 0.15 , respectively. Baseline BCVA significantly improved at 3, 6, 12, 24, and 36 months after PDT (all *P*<0.001) (Fig 2). In the unsuccessful group, the BCVA at baseline and at 1, 3, 6, 12, 24, and 36 months after PDT was 0.32 ± 0.25 , 0.25 ± 0.25 , 0.23 ± 0.27 , 0.22 ± 0.28 , 0.20 ± 0.30 , 0.17 ± 0.20 , and 0.15 ± 0.20 , respectively. Baseline BCVA significantly improved at 24 and 36 months after PDT (*P* = 0.01, *P* = 0.003, respectively) (Fig 2). The BCVA values at each time point were compared between the successful and unsuccessful group at baseline (*P* = 0.034) and at 3 months (*P* = 0.013), 6 months (*P* = 0.014), 12 months (*P* = 0.009), 24 months (*P* = 0.013), and 36 months (*P* = 0.040) after PDT, but not at 1 month after PDT (*P* = 0.129).

SCT changes after half-dose PDT

In the successful group, the mean SCT at baseline and at 1, 3, 6, 12, 24, and 36 months after PDT was $428.7 \pm 15.8 \mu$ m, $365.6 \pm 16.4 \mu$ m, 359.5 ± 15.6 , 352.2 ± 16.2 , 350.9 ± 16.1 , 346.0 ± 15.7 , and $342.8 \pm 16.3 \mu$ m, respectively. After PDT, baseline SCT became significantly thinner at 1, 3, 6, 12, 24, and 36 months (all *P*<0.001) (Fig 3).

In the unsuccessful group, the SCT at baseline and at 1, 3, 6, 12, 24, and 36 months after PDT was $366.4 \pm 31.8 \mu m$, $321.0 \pm 33.1 \mu m$, $325.1 \pm 31.5 \mu m$, $330.2 \pm 32.6 \mu m$, $321.2 \pm 32.5 \mu m$, $304.5 \pm 31.6 \mu m$, and $305.3 \pm 32.9 \mu m$, respectively. After PDT, baseline SCT became

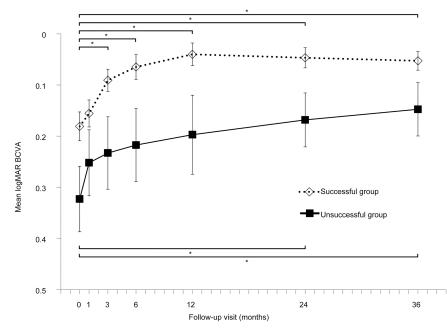

Fig 2. Long-term visual acuity changes following half-dose photodynamic therapy in eyes with chronic central serous chorioretinopathy. Baseline best-corrected visual acuity (BCVA) significantly improved after 3, 6, 12, 24, and 36 months in the successful group and at 24 and 36 months in the unsuccessful group. All values are presented as mean \pm standard error of the mean. **P*<0.05.

https://doi.org/10.1371/journal.pone.0181479.g002

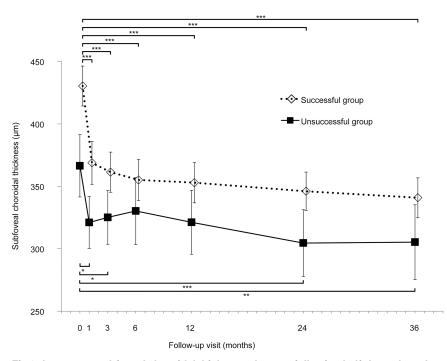

Fig 3. Long-term subfoveal choroidal thickness changes following half-dose photodynamic therapy (PDT) in eyes with chronic central serous chorioretinopathy. After PDT, baseline subfoveal choroidal thickness significantly decreased at each visit in the successful group and at 1, 3, 24, and 36 months in the unsuccessful group. All values are presented as mean \pm standard error of the mean. *P < 0.05, **P < 0.01, ***P < 0.001.

https://doi.org/10.1371/journal.pone.0181479.g003

significantly thinner at 1 month (P = 0.005), 3 months (P = 0.023), 24 months (P < 0.001), and 36 months (P = 0.001); however, baseline SCT was not significantly different at 6 months (P = 0.381) and 12 months (P = 0.067) after PDT.

Subgroup analysis showed that in the PDT effective group, baseline SCT became significantly thinner at 3 months after PDT ($423.2 \pm 14.8 \ \mu m \ vs. 355.8 \pm 14.6 \ \mu m, P < 0.001$). In the PDT ineffective group, baseline SCT did not significantly change at 3 months after PDT ($344.4 \pm 43.6 \ \mu m$ at baseline vs. $332.8 \pm 38.2 \ \mu m$ at 3 months after PDT, P = 0.54). In the PDT effective group, mean baseline relative SCT at 3 months after PDT was significantly smaller than that in the PDT ineffective group ($83.0 \pm 1.4\% \ vs. 97.6 \pm 3.9\%, P = 0.009$).

Multivariate analysis of parameters related with successful PDT and visual acuity 3 years after PDT

Multiple logistic regression analysis showed that unsuccessful PDT was significantly associated with age [odds ratio (OR) = 1.075, 95% confidence interval(CI) 1.007–1.147, P = 0.029)] and BCVA before PDT (OR = 14.5, 95% CI 1.4–157.7, P = 0.026). Multiple regression analysis showed that BCVA at 3 years was significantly associated with BCVA before PDT ($\beta = 0.514$, SE = 0.052, standardized $\beta = 0.751$, 95% CI for $\beta = 0.411-0.617$, P < 0.001).

Discussion

In this long-term study, BCVA and age were the long-term prognostic factors of chronic CSC after half-dose PDT. Fujita et al. reported the 1-year results of half-dose PDT for chronic CSC. According to their study, the unsuccessful cases had significantly lower BCVA at the baseline

than the successful cases.[26] BCVA was a prognostic factor for both the short-term and long-term periods. Age was not a prognostic factor for short-term period, but it was able to predict long-term outcome.

Our study suggested that relatively early PDT may improve outcomes of chronic CSC. Accumulation of serous retinal detachment (SRD) results in damage of photoreceptor cells, [27] retinal atrophy,[28] and RPE damage.[13] Aging is associated with decreased RPE cell density,[29] decreased Arden ratio, and increased time to light peak in the electrooculogram. [30] These reports suggested that accumulation of SRD and aging may cause reduction of RPE function. Inoue et al. reported that eyes without intense hyperfluorescence on ICGA were not responsive to PDT and that the recurrence rate was predicted to be high.[31] This suggested that PDT was effective in resolution of SRD only in cases with high hydrostatic pressure in the choroid. They also suggested that in eyes with CSC and intermediate hyperfluorescence, a disrupted RPE may not tolerate small changes in choroidal hydrostatic pressure, resulting in recurrences. SRD accumulation would occur when hydrostatic pressure in the choroid exceeds RPE tolerance. PDT induces occlusion of the choriocapillaries[32] and reduces hydrostatic pressure in the choroid. As PDT does not restore disrupted RPE, it is not effective in cases with disrupted RPE and intermediate hydrostatic pressure. These findings and our results suggested the importance of relatively early treatment of PDT, before the disruption of RPE.

Our study showed that low BCVA at baseline resulted in low BCVA at 3 years after halfdose PDT. Another long-term study on CSC treated by half-dose PDT showed no correlation between preoperative BCVA and final BCVA.[25] This result was inconsistent with our result. This may be due to the difference in background of the patients. In their study, complete resolution of SRD was observed in all 56 (100%) eyes, the subjects were much younger with a mean age of 45 years, and the genetic background might have been different. Previous shortterm studies also showed a significant correlation between the baseline and final BCVA values. [26, 33] Ooto et al. reported that damage of photoreceptor cells was associated with loss of BCVA.[27]Damage of photoreceptor cells may not be restored even after a prolonged period after half-dose PDT. A relatively early half-dose PDT before the occurrence of visual impairment is important to maintain good visual acuity in eyes with CSC.

The choroid of the eyes with CSC is thicker than that of normal eyes.[10] Previous studies have shown that the choroidal thickness rapidly decreased after successful PDT and that it remained decreased for a year. [14, 34–36] To the best of our knowledge, our study was the first to demonstrate the changes in choroidal thickness of eyes with CSC after PDT in the long term. Choroidal thickness rapidly decreased after PDT, then gradually decreased for the long-term. The decrease in choroidal thickness from 12 months to 36 months after PDT was 8.2 μ m in the successful group. This was very consistent with the results of a previous study on normal eyes, which reported that choroidal thickness decreased by 4.1 μ m for every year increase in age.[37] Therefore, gradual decrease of choroidal thickness may be caused by an aging effect, during which the effect of the PDT may no longer exist. Further study is needed to find the long-term changes in choroidal thickness after PDT.

Uetani et al. previously reported that choroidal thickness remained unchanged after unsuccessful PDT. [38] Our study also showed small changes in SCT in eyes with persistent SRD. These results suggested that decreasing the thickness of the choroid may be the key factor in treating CSC.

In this study, SRD was initially resolved after one session of half-dose PDT in 74 (94%) eyes; of these, 3 (4%) had recurrence within 1 year. In earlier studies on more than 20 eyes with chronic CSC that were followed-up after more than 1 year, the rate of SRD resolution after half-dose PDT was reported to be 83% to 100%, whereas the recurrence rate within 1 year was reported to be 0% to 10%.[22, 24–26] These results were comparable to those of our study.

Our results showed that SRD recurrence continued to occur during the long-term follow up period;10 (14%) eyes had recurrence within the entire follow-up period of more than 3 years (Fig 1). Therefore, long-term follow up is necessary for early detection of recurrence after complete SRF absorption.

This study had several limitations, including its retrospective and nonrandomized design. It also carried a selection bias on subjects with poor prognosis, because the design had a long follow-up period. The duration of symptoms was not added to the independent variables for the analysis because some patients have a long history of CSC and did not remember the exact duration of symptoms.

In conclusion, half-dose PDT for chronic CSC had high anatomical and functional success rates in the long-term follow-up period of more than 3 years. BCVA and age were the long-term prognostic factors of chronic CSC treated by half-dose PDT. Low BCVA and old age were associated with recurrence and persistence of SRD. In addition, low baseline BCVA resulted in low BCVA at 3 years after half-dose PDT. Relatively early half-dose PDT is recommended in order to maintain good visual function of patients with chronic CSC.

Supporting information

S1 Table. Dataset of patients. (PDF)

Author Contributions

Conceptualization: Fuminori Haga, Ruka Maruko, Chiaki Sato, Keiko Kataoka, Yasuki Ito, Hiroko Terasaki.

Data curation: Fuminori Haga, Ruka Maruko, Chiaki Sato, Keiko Kataoka, Yasuki Ito.

Formal analysis: Fuminori Haga, Ruka Maruko, Chiaki Sato, Keiko Kataoka, Yasuki Ito.

Funding acquisition: Yasuki Ito, Hiroko Terasaki.

- Investigation: Fuminori Haga, Ruka Maruko, Chiaki Sato, Keiko Kataoka, Yasuki Ito, Hiroko Terasaki.
- Methodology: Fuminori Haga, Ruka Maruko, Chiaki Sato, Keiko Kataoka, Yasuki Ito, Hiroko Terasaki.
- **Project administration:** Fuminori Haga, Ruka Maruko, Keiko Kataoka, Yasuki Ito, Hiroko Terasaki.

Resources: Fuminori Haga, Ruka Maruko, Chiaki Sato, Keiko Kataoka.

Supervision: Fuminori Haga, Ruka Maruko, Keiko Kataoka, Yasuki Ito, Hiroko Terasaki.

Validation: Fuminori Haga, Ruka Maruko, Keiko Kataoka, Yasuki Ito, Hiroko Terasaki.

Visualization: Fuminori Haga, Ruka Maruko, Chiaki Sato, Keiko Kataoka, Yasuki Ito.

Writing - original draft: Fuminori Haga, Ruka Maruko, Yasuki Ito, Hiroko Terasaki.

Writing – review & editing: Fuminori Haga, Ruka Maruko, Chiaki Sato, Keiko Kataoka, Yasuki Ito, Hiroko Terasaki.

References

 Gass JD. Pathogenesis of disciform detachment of the neuroepithelium. Am J Ophthalmol. 1967; 63(3): Suppl:1–139. Epub 1967/03/01. PMID: 6019308.

- Tsai DC, Chen SJ, Huang CC, Chou P, Chung CM, Chan WL, et al. Risk of central serous chorioretinopathy in adults prescribed oral corticosteroids: a population-based study in Taiwan. Retina. 2014; 34 (9):1867–74. https://doi.org/10.1097/IAE.00000000000159 PMID: 24743638.
- Carvalho-Recchia CA, Yannuzzi LA, Negrao S, Spaide RF, Freund KB, Rodriguez-Coleman H, et al. Corticosteroids and central serous chorioretinopathy. Ophthalmology. 2002; 109(10):1834–7. PMID: 12359603.
- Chumbley LC, Frank RN. Central serous retinopathy and pregnancy. Am J Ophthalmol. 1974; 77 (2):158–60. PMID: 4855826.
- Gelber GS, Schatz H. Loss of vision due to central serous chorioretinopathy following psychological stress. Am J Psychiatry. 1987; 144(1):46–50. Epub 1987/01/01. https://doi.org/10.1176/ajp.144.1.46 PMID: 3799839.
- Yannuzzi LA. Type A behavior and central serous chorioretinopathy. Trans Am Ophthalmol Soc. 1986; 84:799–845. PMID: 3590481; PubMed Central PMCID: PMCPMC1298752.
- Haimovici R, Koh S, Gagnon DR, Lehrfeld T, Wellik S, Central Serous Chorioretinopathy Case-Control Study G. Risk factors for central serous chorioretinopathy: a case-control study. Ophthalmology. 2004; 111(2):244–9. https://doi.org/10.1016/j.ophtha.2003.09.024 PMID: 15019370.
- Bennett G. Central serous retinopathy. Br J Ophthalmol. 1955; 39(10):605–18. PMID: <u>13260557</u>; PubMed Central PMCID: PMCPMC1324597.
- 9. Prunte C, Flammer J. Choroidal capillary and venous congestion in central serous chorioretinopathy. Am J Ophthalmol. 1996; 121(1):26–34. PMID: 8554078.
- Imamura Y, Fujiwara T, Margolis R, Spaide RF. Enhanced depth imaging optical coherence tomography of the choroid in central serous chorioretinopathy. Retina. 2009; 29(10):1469–73. Epub 2009/11/ 10. https://doi.org/10.1097/IAE.0b013e3181be0a83 PMID: 19898183.
- Klein ML, Van Buskirk EM, Friedman E, Gragoudas E, Chandra S. Experience with nontreatment of central serous choroidopathy. Arch Ophthalmol. 1974; 91(4):247–50. PMID: 4621147.
- Gilbert CM, Owens SL, Smith PD, Fine SL. Long-term follow-up of central serous chorioretinopathy. Br J Ophthalmol. 1984; 68(11):815–20. PMID: 6541945; PubMed Central PMCID: PMC1040477.
- Imamura Y, Fujiwara T, Spaide RF. Fundus autofluorescence and visual acuity in central serous chorioretinopathy. Ophthalmology. 2011; 118(4):700–5. <u>https://doi.org/10.1016/j.ophtha.2010.08.017</u> PMID: 21055816.
- Chan WM, Lam DS, Lai TY, Tam BS, Liu DT, Chan CK. Choroidal vascular remodelling in central serous chorioretinopathy after indocyanine green guided photodynamic therapy with verteporfin: a novel treatment at the primary disease level. Br J Ophthalmol. 2003; 87(12):1453–8. PMID: <u>14660450</u>; PubMed Central PMCID: PMC1920573.
- Yannuzzi LA, Slakter JS, Gross NE, Spaide RF, Costa D, Huang SJ, et al. Indocyanine green angiography-guided photodynamic therapy for treatment of chronic central serous chorioretinopathy: a pilot study. Retina. 2003; 23(3):288–98. PMID: 12824827.
- Cardillo Piccolino F, Eandi CM, Ventre L, Rigault de la Longrais RC, Grignolo FM. Photodynamic therapy for chronic central serous chorioretinopathy. Retina. 2003; 23(6):752–63. PMID: 14707823.
- Taban M, Boyer DS, Thomas EL, Taban M. Chronic central serous chorioretinopathy: photodynamic therapy. Am J Ophthalmol. 2004; 137(6):1073–80. <u>https://doi.org/10.1016/j.ajo.2004.01.043</u> PMID: 15183792.
- Moon JW, Yu HG, Kim TW, Kim HC, Chung H. Prognostic factors related to photodynamic therapy for central serous chorioretinopathy. Graefes Arch Clin Exp Ophthalmol. 2009; 247(10):1315–23. https:// doi.org/10.1007/s00417-009-1104-8 PMID: 19421764.
- Colucciello M. Choroidal neovascularization complicating photodynamic therapy for central serous retinopathy. Retina. 2006; 26(2):239–42. PMID: 16467692.
- Lee PY, Kim KS, Lee WK. Severe choroidal ischemia following photodynamic therapy for pigment epithelial detachment and chronic central serous chorioretinopathy. Jpn J Ophthalmol. 2009; 53(1):52–6. https://doi.org/10.1007/s10384-008-0613-z PMID: 19184311.
- Lai TY, Chan WM, Li H, Lai RY, Liu DT, Lam DS. Safety enhanced photodynamic therapy with half dose verteporfin for chronic central serous chorioretinopathy: a short term pilot study. Br J Ophthalmol. 2006; 90(7):869–74. Epub 2006/04/07. https://doi.org/10.1136/bjo.2006.090282 PMID: 16597666; PubMed Central PMCID: PMCPmc1857171.
- Chan WM, Lai TY, Lai RY, Tang EW, Liu DT, Lam DS. Safety enhanced photodynamic therapy for chronic central serous chorioretinopathy: one-year results of a prospective study. Retina. 2008; 28 (1):85–93. Epub 2008/01/11. https://doi.org/10.1097/IAE.0b013e318156777f PMID: 18185143.

- Chan WM, Lai TY, Lai RY, Liu DT, Lam DS. Half-dose verteporfin photodynamic therapy for acute central serous chorioretinopathy: one-year results of a randomized controlled trial. Ophthalmology. 2008; 115(10):1756–65. https://doi.org/10.1016/j.ophtha.2008.04.014 PMID: 18538401.
- Karakus SH, Basarir B, Pinarci EY, Kirandi EU, Demirok A. Long-term results of half-dose photodynamic therapy for chronic central serous chorioretinopathy with contrast sensitivity changes. Eye (Lond). 2013; 27(5):612–20. Epub 2013/03/23. <u>https://doi.org/10.1038/eye.2013.24</u> PMID: 23519277; PubMed Central PMCID: PMCPmc3650272.
- Tseng CC, Chen SN. Long-term efficacy of half-dose photodynamic therapy on chronic central serous chorioretinopathy. Br J Ophthalmol. 2015. Epub 2015/02/15. <u>https://doi.org/10.1136/bjophthalmol-2014-305353 PMID: 25680621.</u>
- Fujita K, Imamura Y, Shinoda K, Matsumoto CS, Mizutani Y, Hashizume K, et al. One-year outcomes with half-dose verteporfin photodynamic therapy for chronic central serous chorioretinopathy. Ophthalmology. 2015; 122(3):555–61. Epub 2014/12/03. https://doi.org/10.1016/j.ophtha.2014.09.034 PMID: 25444637.
- Ooto S, Hangai M, Sakamoto A, Tsujikawa A, Yamashiro K, Ojima Y, et al. High-resolution imaging of resolved central serous chorioretinopathy using adaptive optics scanning laser ophthalmoscopy. Ophthalmology. 2010; 117(9):1800–9, 9 e1-2. https://doi.org/10.1016/j.ophtha.2010.01.042 PMID: 20673590.
- Wang MS, Sander B, Larsen M. Retinal atrophy in idiopathic central serous chorioretinopathy. Am J Ophthalmol. 2002; 133(6):787–93. Epub 2002/05/31. PMID: 12036670.
- 29. Panda-Jonas S, Jonas JB, Jakobczyk-Zmija M. Retinal pigment epithelial cell count, distribution, and correlations in normal human eyes. Am J Ophthalmol. 1996; 121(2):181–9. PMID: 8623888.
- Thavikulwat AT, Lopez P, Caruso RC, Jeffrey BG. The effects of gender and age on the range of the normal human electro-oculogram. Doc Ophthalmol. 2015. Epub 2015/10/18. <u>https://doi.org/10.1007/s10633-015-9514-x PMID: 26474906</u>.
- Inoue R, Sawa M, Tsujikawa M, Gomi F. Association between the efficacy of photodynamic therapy and indocyanine green angiography findings for central serous chorioretinopathy. Am J Ophthalmol. 2010; 149(3):441–6.e1-2. Epub 2010/02/23. https://doi.org/10.1016/j.ajo.2009.10.011 PMID: 20172070.
- Schlotzer-Schrehardt U, Viestenz A, Naumann GO, Laqua H, Michels S, Schmidt-Erfurth U. Doserelated structural effects of photodynamic therapy on choroidal and retinal structures of human eyes. Graefes Arch Clin Exp Ophthalmol. 2002; 240(9):748–57. https://doi.org/10.1007/s00417-002-0517-4 PMID: 12271373.
- Lim JI, Glassman AR, Aiello LP, Chakravarthy U, Flaxel CJ, Spaide RF, et al. Collaborative retrospective macula society study of photodynamic therapy for chronic central serous chorioretinopathy. Ophthalmology. 2014; 121(5):1073–8. https://doi.org/10.1016/j.ophtha.2013.11.040 PMID: 24439758.
- Maruko I, lida T, Sugano Y, Ojima A, Ogasawara M, Spaide RF. Subfoveal choroidal thickness after treatment of central serous chorioretinopathy. Ophthalmology. 2010; 117(9):1792–9. Epub 2010/05/18. https://doi.org/10.1016/j.ophtha.2010.01.023 PMID: 20472289.
- Pryds A, Larsen M. Choroidal thickness following extrafoveal photodynamic treatment with verteporfin in patients with central serous chorioretinopathy. Acta Ophthalmol. 2012; 90(8):738–43. <u>https://doi.org/ 10.1111/j.1755-3768.2011.02157.x PMID: 21586096.</u>
- Maruko I, lida T, Sugano Y, Furuta M, Sekiryu T. One-year choroidal thickness results after photodynamic therapy for central serous chorioretinopathy. Retina. 2011; 31(9):1921–7. https://doi.org/10. 1097/IAE.0b013e31822bf6b1 PMID: 21878850.
- Wei WB, Xu L, Jonas JB, Shao L, Du KF, Wang S, et al. Subfoveal choroidal thickness: the Beijing Eye Study. Ophthalmology. 2013; 120(1):175–80. Epub 2012/09/27. https://doi.org/10.1016/j.ophtha.2012. 07.048 PMID: 23009895.
- Uetani R, Ito Y, Oiwa K, Ishikawa K, Terasaki H. Half-dose vs one-third-dose photodynamic therapy for chronic central serous chorioretinopathy. Eye (Lond). 2012; 26(5):640–9. Epub 2012/05/11. <u>https://doi.org/10.1038/eye.2012.66</u> PMID: 22573069; PubMed Central PMCID: PMC3351069.